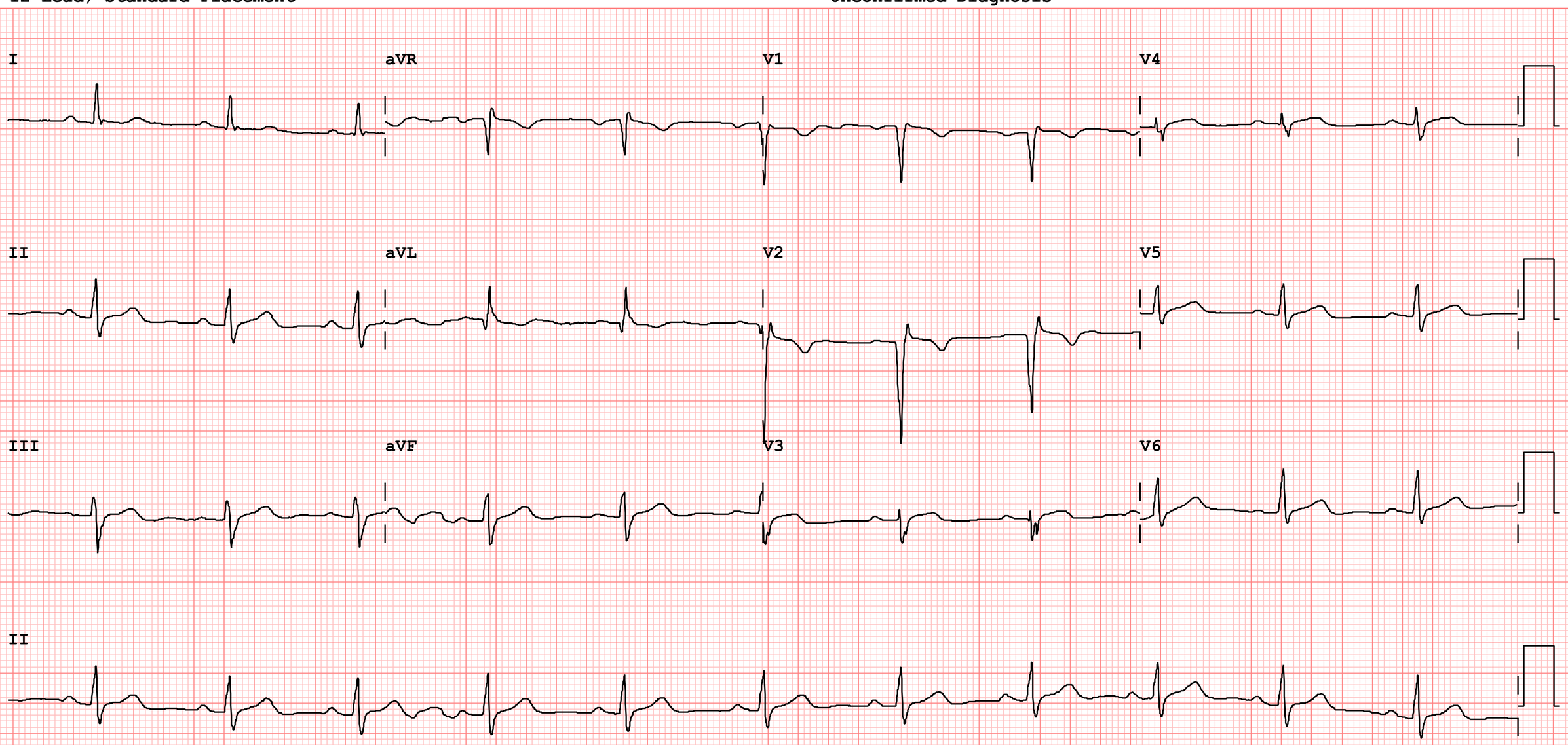
SINGIREDDY SUDHAKARREDDY 19/07/2022 16:08:01

57 Years Male SRINIVASA HEART CENTRE,HNK,WGL.

Rate	68	. SINUS TACHYCARDIA.....rate> 99
RR	882	. MULTIFORM VENTRICULAR PREMATURE COMPLEXES.....short R-R, variable morphology
PR	186	. ANTEROSEPTAL INFARCT, AGE INDETERMINATE.....Q >35mS, T neg, V1-V2
QRSD	104	. MINIMAL ST ELEVATION, INFERIOR LEADS.....ST >0.06mV, II III aVF
QT	382	. LATERAL LEADS ARE ALSO INVOLVED.....lat Q or ST-T abnormalities
QTcB	407	. BASELINE WANDER IN LEAD(S) V2,V5,V6
QTcF	398	
--AXIS--		
P	42	
QRS	17	
T	76	

- ABNORMAL ECG -

12 Lead; Standard Placement Unconfirmed Diagnosis



Device: Speed: 25 mm/sec Limb: 10 mm/mV Chest: 10.0 mm/mV F 60~ 0.15-150 Hz 100B CL P?